

The Effect of Chitosan Extracted From Iraqi Freshwater Crab and Marine Shrimp on Bone Healing (Experimental Study on Sheep)

Hani M. Khlaif¹, Mohammed K. Hasouni^{2*}

^{1,2*}Department of Oral and Maxillofacial Surgery, College of Dentistry, University of Mosul, Mosul, Iraq.

ABSTRACT

Aims: The aims of this study is to evaluate the effect of chitosan prepared from Iraqi freshwater crabs and marine shrimps in accelerating bone healing in surgically created bone defects in sheep.

Materials and Methods: Five healthy male sheep were included in the experiment. Each sheep model was to serve as four observation subgroups where each limb in the same sheep represented a specific observation period and according to a pre-planned sacrifice schedule. In each limb, four monocortical defects were created, three filled with three chitosan samples of different sources and one defect left empty (negative control). Chitosan tissue responses in addition to its effect on accelerating bone healing were evaluated radio graphically and histopathologically at two, four, six and eight weeks post-surgical intervals.

Results: In this study, radio graphically there was a trend of greater radiopacity (represented by increase in mean gray scale) in all chitosan filled bone defects when comparing with negative control bone defects. Histopathologically, more osteoid tissue formation was observed at fourth, sixth and eighth postoperative periods in all chitosan filled bone defect in comparison with negative bone defects.

Conclusion: The chitosan was concluded to be a natural biocompatible biomaterial enhancing and accelerating bone formation.

Key words: Chitosan Extracted, Freshwater Crab, Marine Shrimp, Bone Healing

INTRODUCTION

Bone defects, may develop following tumor removal, dental and bone lesion or due to periodontal tissue disease are serious challenges which need bone repair. The conventional methods of bone repair which commonly are used, such as autografts and allografts have their own problems and drawbacks. Autografts have limited materials availability and may result in donor site morbidity¹. Allografts using may be more desirable in some cases, but the possible immune reaction and infection transmission limit their application. Today, naturally derived biomaterials have been attracting scientist's interest all over the world. Recently a special attention has been made toward using the materials which are derived from nature. Such materials would have some advantages over synthetic ones. Most notably, they have been shown to yield faster healing and expect to exhibit greater compatibility with bone^{2,3}.

This study was an attempt for histological and radiographical evaluation of the effect of chitosan prepared from Iraqi freshwater crabs and marine shrimps in accelerating bone healing in surgically created bone defects in sheep.

MATERIALS AND METHODS

Experimental animals:

A total number of 5 healthy male sheep with an average age (8-10months) and weighing at least (25-30 kilograms) were included in the study. They were examined by a veterinarian to rule out the presence of any disease, to check general health

and condition of the animal before the surgical procedures. The animals were housed at the animal housing unit in the College of Dentistry / Mosul University throughout the period of study until sacrifice time. Their health and feeding was regularly supervised by a veterinarian doctor.

Surgical Procedure:

Each sheep model was to serve as four observation subgroups where each limb in the same sheep represented a specific observation period and according to a pre-planned sacrifice schedule.

For general anesthesia (induction and maintenance), an intramuscular injection of a mixture containing (10mg/ml/kg) Ketamine hydrochloride general anesthetic agent and (2mg/ml/kg) Xylazine sedative, analgesic solution was given ⁴. A sufficient incision was made along the lateral longitudinal axis of bone of the limb including both skin and periosteum. A full-thickness flap was reflected by a periosteal elevator to expose the bony segment of each tibia or radius. For the creation of standardized bone defects, a trephine bur of 6 mm width and 4 mm depth level mounted on a straight angle handpiece was used. The trephine bur was positioned perpendicular to the long axis of bone surface and at a speed of 1000 revolutions per minute during the preparation of the defects. Four standard bone defects of 6 mm width and 4 mm depth, more than 6mm apart were made in each tibia or radius.

These bone defects are done under continuous irrigation with cold normal sterile 0.9% physiological saline. From a proximal to distal orientation, the first defect was gently packed with crab derived chitosan (Cr-chitosan) the second defect left to be filled with blood (negative control), the third defect filled with shrimp derived chitosan (Shr-chitosan) and the fourth filled with standard chitosan material brought from china (S-chitosan). At completion, the wound was inspected, and the flap was gently reapproximated and primary wound closure was performed using 3-0 non resorbable black silk suture. Intramuscular injection of antibiotic Ox tetracycline 20 mg /ml / 10 kg B.W and intramuscular injection of Diclofenac sodium 1ml/ 10 kg B.W per day were given for 5 days postoperatively ^{5,6}. At the completion of planned surgery schedule for each sheep, all animals were slaughtered by a licensed butcher and the portion of limb with the defects were separated from the body and placed in neutral buffered formalin 10%⁷.

Radiographical evaluation of bone healing

Conventional radiography was taken for each specimen using occlusal radiographic films (Kodak Ultra-speed Dental films / USA) with the following settings pre-adjusted: Cone to object distance (30 cm), Kilo voltage (Kv): 70, milliAmp: 8 and Time of exposure: 0.8 seconds

For each occlusal film, a 1cm piece of stainless steel wire was placed nearby each specimen. This piece was placed on each of the occlusal films before exposure. The purpose was to aid in setting a scale of measurement when using software image analysis. After film processing, digital images (in JPG format) were obtained by using a high resolution scanner at 2400dpi resolution for all occlusal films in order to be subjected to a computerized software image analysis program (Image j software program / version 1.48v) and this was the objective modality for assessment.

RESULTS

Radiographical assessment of bone defect healing between groups

A- Two Weeks

At two week intervals, Kruskal-Wallis test results (Chi-Square) for mean gray scale values showed no statistical significance among the four groups, table (1) and figure (1- A).

Table (1) Mean gray scale value comparison among the four groups at two weeks post – surgery.

Group	No.	Mean	±SD	Chi-Square	Sig.
-ve control	5	66.53	1.75	0.852	0.837
Crab source	5	65.96	2.26		
shrimp source	5	67	0.85		
+ve control	5	66.52	1.75		

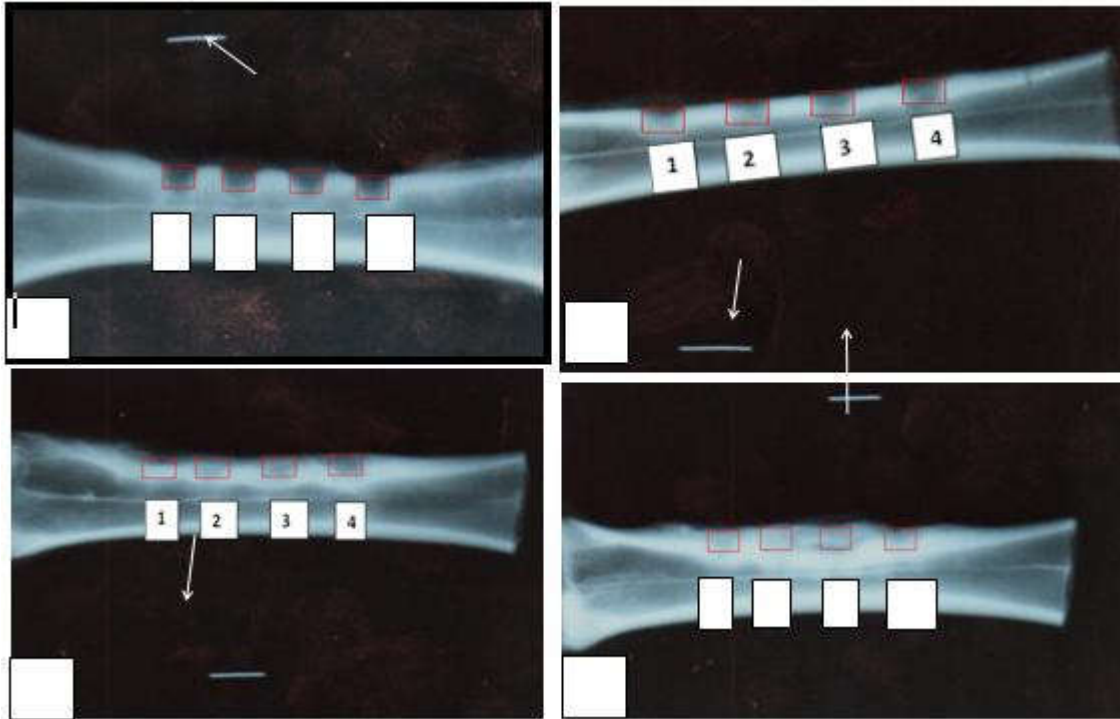

Figure (1): radiographic picture of sheep tibia showing 10 mm stainless-steel wire (arrow). A: at two weeks interval post-Surgery, B: at four weeks interval post-Surgery, C: at six weeks interval post-Surgery and D: at eight weeks interval post-Surgery, : 1= represents the surgical bone defect filled with crab shell derived chitosan)Cr-chitosan(; 2= represents the surgical bone defects left filled with blood)-ve control); 3= represents the surgical bone defect filled with shrimp shell derived chitosan)Shr-chitosan(; 4= represent the surgical bone defects filled with standard or imported chitosan (+ve Control).

B- Four Week

At four week intervals, Kruskal-Wallis test results (Chi-Square) for mean gray scale values showed a significant difference among the four groups, table (2) and figure (1- B).

Table (2) Mean gray scale values comparison among the four groups at four weeks post – surgery interval.

Group	No.	Mean	±SD	Chi-Square	Sig.
-ve control	5	115.51	4.24	10.749	0.013
Crab source	5	137.352.2	3.34		
shrimp source	5	137.410.8	4.02		
+ve control	5	137.311.7	3.89		

In the Mann-Whitney test, the results showed a statistically significant difference for mean gray scale values between the negative control group at four week interval and values of the other three groups but no significant difference between crab source, shrimp source and positive groups at this interval, table (3).

Table (3) Mann- Whitney test comparison among the four groups at four weeks post – surgery.

Groups	Value Si	g.
-ve control vs. crab source	0.000	0.009
-ve control vs. shrimp source	0.000	0.009
-ve control vs. +ve control	0.000	0.009

Crab source vs. shrimp source	11.000	0.754
Crab source vs. +ve source	12.000	0.917
shrimp source vs. +ve source	12.000	0.917

C- Six Weeks

At six week post-surgery intervals, Kruskal-Wallis test results (Chi-Square) for mean gray scale values showed no statistical significance between the four group defects table (4) and Figure(1-C).

Table (4) Mean gray scale value comparison among four groups at six weeks post – surgery.

Group	No.	Mean	±SD	Chi-Square	Sig.
-ve control	5	142.95	1.58	6.754	0.080
Crab source	5	145.20	1.86		
shrimp source	5	145.22	1.25		
+ve control	5	145.76	1.72		

D- Eight Weeks

At eight week post-surgery intervals, Kruskal-Wallis test results (Chi-Square) for mean gray scale values of surgical bone defects showed no statistical significance difference between the groups table (5) and figure (1-D).

Table (5) Mean gray scale values comparison among four groups at eight weeks post – surgery.

Group	No.	Mean	±SD	Chi-Square	Sig.
-ve control	5	143.16	1.99	6.112	0.106
Crab source	5	145.69	2.55		
shrimp source	5	145.73	1.26		
+ve control	5	146.76	2.09		

Histopathological Finding Assessment of Surgical Bone Defects Healing Between Groups.

The histopathological examination was performed by two histopathologists and the researcher in a blind manner. Results and grading of each microscopical finding or criteria depended (inflammation, granulation tissue formation, fibrous tissue formation and presence of osteoid tissue) were recorded for each slide.

A- Two Weeks Period

At the end of the second week post-surgery, Kruskal-Wallis test analysis (Chi-Square) to compare among the four groups in concerning the inflammation and granulation tissue formation means score values showed highly statistical significance difference among the four groups, table(6) and Table (8). Concerning fibrous and osteoid tissue formation, no significant difference was detected among the four groups table (7). By using Mann-Whitney test to compare between each two groups, the results showed significant difference in inflammation and granulation tissue means score values between negative control group when compared with other three groups table (10), table (11) and figure(2) .

Table (6) Inflammation means score values comparison among the four groups at two weeks post – surgery.

Group	No.	Mean	±SD	Chi-Square	Sig.
--ve control	5	1.54	0.22	9.684	0.021
Crab source	5	2.26	0.48		
shrimp source	5	2.32	0.46		
+ve control	5	2.26	0.43		

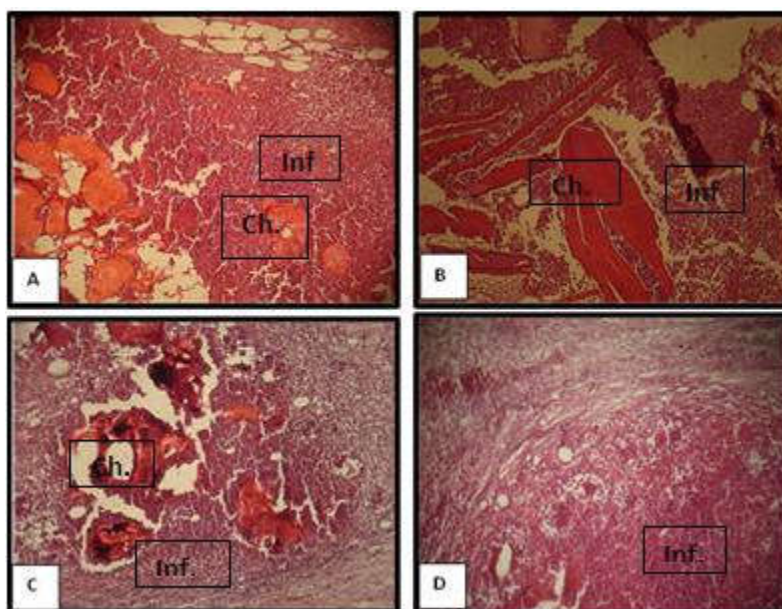

Figure (2): Microphotographs of histological sections taken from the surgical bone defects after two weeks interval. A= positive control, B= shrimp source chitosan, C= crab source chitosan, D= negative control. The four sections have shown sever inflammatory reaction (Inf.)with erosion and degradation of chitosan particles (Ch.) (H&E,Magnification=10X).

Table (7) Mann-Whitney test values of inflammation mean score in surgical bone defects at two weeks post – surgery interval.

Groups	Value	Sig.
-ve control vs. crab source	1.500	0.017
-ve control vs. shrimp source	1.500	0.016
-ve control vs. +ve control	0.000	0.007
Crab source vs. shrimp source	11.000	0.736
Crab source vs. +ve control	12.000	0.913
shrimp source vs. +ve control	10.000	0.584

Table (8) Granulation tissue formation means score values comparison among the four groups at two weeks post – surgery.

Group	No.	Mean	±SD	Chi-Square	Sig.
--ve control	5	1.76	0.13	11.819	0.008
Crab source	5	2.72	0.38		
shrimp source	5	2.72	0.38		
+ve control	5	2.66	0.48		

Table (9) Mann-Whitney test values of granulation tissue formation mean score in surgical bone defects at two weeks post – surgery interval.

Groups	Value Si	g.
-ve control vs. crab source	0.000	0.006
-ve control vs. shrimp source	0.000	0.006
-ve control vs. +ve control	0.000	0.009

Crab source vs. shrimp source	12.500	1.000
Crab source vs. +ve control	11.500	0.811
shrimp source vs. +ve control	11.500	0.811

Table (10) Fibrous tissue formation means score values comparison among the four groups at two weeks post – surgery.

Group	No.	Mean	±SD	Chi-Square	Sig.
--ve control	5	0.84	0.22	0.144	0.986
Crab source	5	0.76	0.13		
shrimp source	5	0.74	0.29		
+ve control	5	0.74	0.29		

Table (11) Osteoid tissue formation means score values comparison among the four groups at two weeks post – surgery.

Group	No.	Mean	±SD	Chi-Square	Sig.
--ve control	5	0.00	0.00	0.00	1.00
Crab source	5	0.00	0.00		
shrimp source	5	0.00	0.00		
+ve control	5	0.00	0.00		

B- Four Weeks Period

At the end of the four weeks post-surgery interval, Kruskal-Wallis test analysis (Chi-Square) for granulation tissue and osteoid tissue formation means score values showed highly statistical significance difference among the four groups table (13) and table (16) and figure (3) . By using Mann-whitney test to compare between each two groups, the results showed significant difference in granulation and osteoid tissue means score values between negative control group when compared with other three groups, table (14) and table (17).

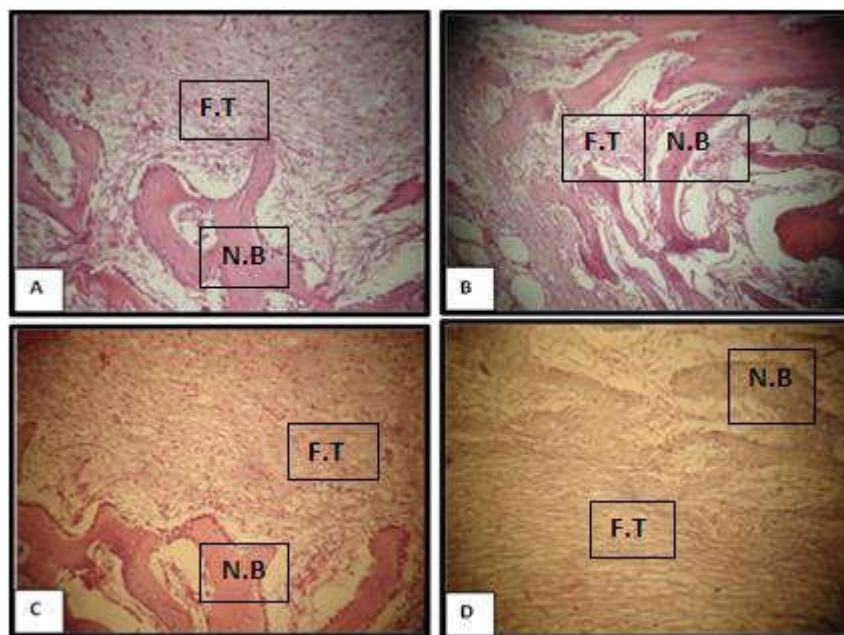

Figure (3): Microphotographs of histological sections taken from the surgical bone defects after four weeks interval. A= positive control, B= shrimp source chitosan, C= crab source chitosan, D= negative control. The four sections have shown fibrous tissue formation (F.T) in addition to new bone formation (N.B). (H&E, Magnification=10X).

Concerning the inflammation and fibrous tissue formation, no significant difference was detected among the four groups at four weeks post-surgery intervals table (12) and table (15).

Table (12) Inflammation means score values comparison among the four groups at four weeks post – surgery.

Group	No.	Mean	±SD	Chi-Square	Sig.
--ve control	5	0.94	0.32	6,823	0.078
Crab source	5	0.40	0.30		
shrimp source	5	0.40	0.30		
+ve control	5	0.38	0.37		

Table (13) Granulation tissue formation means score values comparison among the four groups at four weeks post – surgery.

Group	No.	Mean	±SD	Chi-Square	Sig.
--ve control	5	1.68	0.25	11.400	0.01
Crab source	5	0.68	0.25		
shrimp source	5	0.68	0.25		
+ve control	5	0.66	0.35		

Table (14) Mann-Whitney test values of granulation tissue formation mean score in surgical bone defects at four weeks post – surgery interval.

Groups	Value Si	g.
-ve control vs. crab source	0.000	0.007
-ve control vs. shrimp source	0.000	0.007
-ve control vs. +ve control	0.000	0.008
Crab source vs. shrimp source	12.500	1.000
Crab source vs. +ve control	12.500	1.000
shrimp source vs. +ve control	12.500	1.000

Table (15) Fibrous tissue formation means score values comparison among the four groups at four weeks post – surgery.

Group	No.	Mean	±SD	Chi-Square	Sig.
--ve control	5	1.94	0.13	2.117	0.549
Crab source	5	2.26	0.43		
shrimp source	5	2.20	0.49		
+ve control	5	2.34	0.61		

Table (16) Osteoid tissue formation means score values comparison among the four groups at four weeks post – surgery.

Group	No.	Mean	±SD	Chi-Square	Sig.
--ve control	5	0.12	0.16	13.274	0.004
Crab source	5	0.76	0.13		
shrimp source	5	0.82	0.16		
+ve control	5	0.76	0.13		

Table (17) Mann-Whitney test values of osteoid tissue formation mean score in surgical bone defects at four weeks post – surgery interval.

Groups	Value	Sig.
-ve control vs. crab source	0.000	0.007
-ve control vs. shrimp source	0.000	0.007
-ve control vs. +ve control	0.000	0.008
Crab source vs. shrimp source	12.500	1.000
Crab source vs. +ve control	12.500	1.000
shrimp source vs. +ve control	12.500	1.000

C- Six Weeks Period

At the end of the six weeks post- surgery interval, Kruskal-Wallis test analysis (Chi-Square) to compare among the four groups in concerning inflammation, granulation tissue and fibrous tissue formation means score values showed no statistical significance difference table (18), table (19) and table(20).

Concerning the osteoid tissue formation, significant difference was detected among the four groups table (21). By using Mann-whitney test to compare between each two groups, the results showed only significant difference between osteoid tissue formation means score values in negative control group when compared with other three groups table (22) and figure(4) .

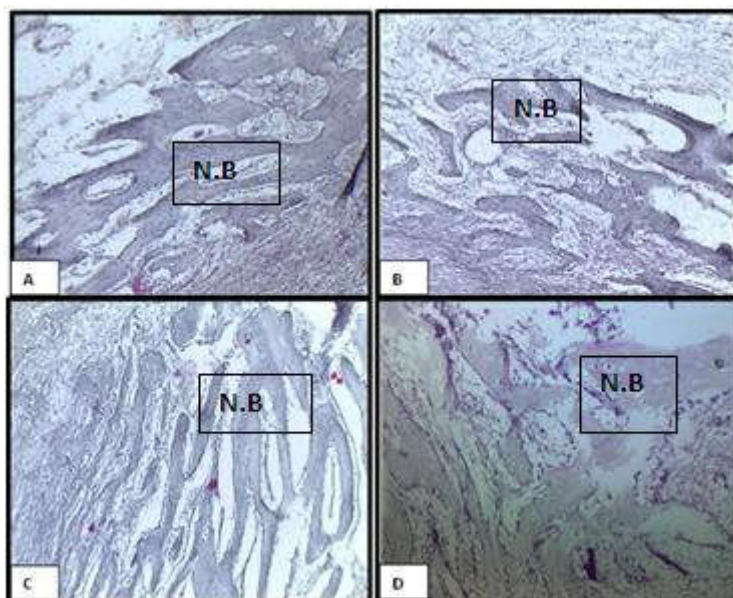

Figure (4): Microphotographs of histological sections taken from the surgical bone defects after six weeks interval. A= positive control, B= shrimp source chitosan, C= crab source chitosan, D= negative control. Sections have shown Progressive new bone formation (N.B). (H&E, Magnification=10X).

Table (18) Inflammation means score values comparison among the four groups at six weeks post – surgery.

Group	No.	Mean	±SD	Chi-Square	Sig.
--ve control	5	0.62	0.19	6.854	0.077
Crab source	5	0.26	0.29		
shrimp source	5	0.32	0.25		
+ve control	5	0.24	0.13		

Table (19) Granulation tissueformation means score values comparison among the four groups at six weeks post – surgery.

Group	No.	Mean	±SD	Chi-Square	Sig.
--ve control	5	0.54	0.13	7.226	0.065
Crab source	5	0.18	0.16		
shrimp source	5	0.18	0.16		
+ve control	5	0.20	0.31		

Table (20) Fibrous tissueformation means score values comparison among the four groups at six weeks post – surgery.

Group	No.	Mean	±SD	Chi-Square	Sig.
--ve control	5	2.34	0.61	0.722	0.868
Crab source	5	2.52	0.45		
shrimp source	5	2.46	0.55		
+ve control	5	2.52	0.45		

Table (21) Osteoid tissueformation means score values comparison among the four groups at six weeks post – surgery.

Group	No.	Mean	±SD	Chi-Square	Sig.
--ve control	5	1.88	0.16	10.224	0.017
Crab source	5	2.58	0.38		
shrimp source	5	2.52	0.45		
+ve control	5	2.32	0.41		

Table (22) Mann-Whitney test values of osteoid tissue formation mean score in surgical bone defects at six weeks post – surgery interval.

Groups	Value	Sig.
-ve control vs. crab source	0.000	0.007
-ve control vs. shrimp source	1.500	0.017
-ve control vs. +ve control	3.000	0.033
Crab source vs. shrimp source	11.000	0.792
Crab source vs. +ve control	7.000	0.212
shrimp source vs. +ve control	9.000	0.439

D- Eight Weeks Period

At the end of the eight weeks post- surgery interval, Kruskal-Wallis test analysis (Chi-Square) to compare among the four groups in concerning inflammation, granulation tissue and fibrous tissue formation means score values showed no statistical significance difference table (23), table (24) and table (25).

Concerning the osteoid tissue formation, significant difference was detected among the four groups, table (26) and figure (5). By using Mann-Whitney test to compare between each two groups, the results showed significant difference between osteoid tissue means score values in negative control group when compared with other three groups table (27).

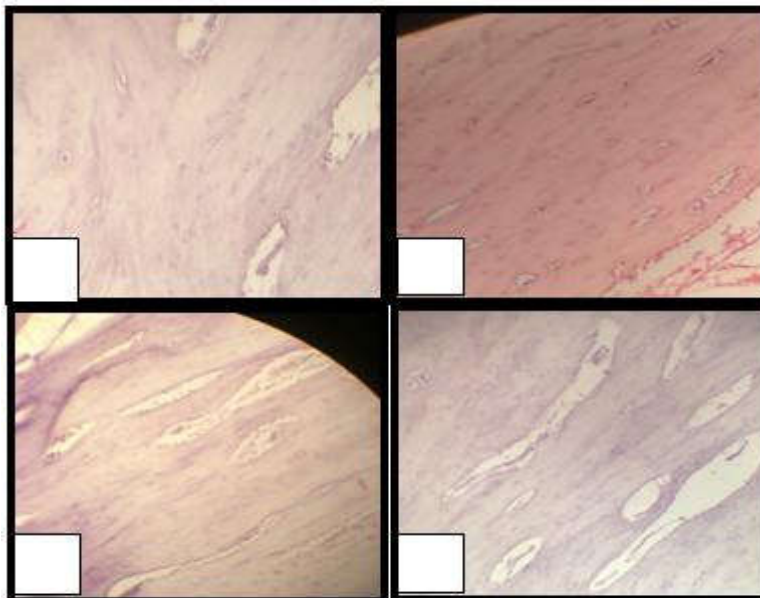

Figure (5): Microphotographs of histological sections taken from the surgical bone defects after eight weeks interval. A= positive control, B= shrimp source chitosan, C= crab source chitosan, D= negative control. Sections have shown complete bone formation(H&E, Magnification=10X).

Table (23) Inflammation means score values comparison among the four groups at eight weeks post – surgery.

Group	No.	Mean	±SD	Chi-Square	Sig.
--ve control	5	0.46	0.22	7.558	0.056
Crab source	5	0.12	0.16		
shrimp source	5	0.12	0.16		
+ve control	5	0.12	0.16		

Table (24) Granulation tissue formation means score values comparison among the four groups at eight weeks post – surgery.

Group	No.	Mean	±SD	Chi-Square	Sig.
--ve control	5	0.36	0.134	7.77	0.054
Crab source	5	0.12	0.164		
shrimp source	5	0.06	0.134		
+ve control	5	0.12	0.164		

Table (25) Fibrous tissue formation means score values comparison among the four groups at eight weeks post – surgery.

Group	No.	Mean	±SD	Chi-Square	Sig.
--ve control	5	2.40	0.548	0.924	0.475
Crab source	5	2.46	0.508		
shrimp source	5	2.52	0.455		
+ve control	5	2.46	0.508		

Table (26) Osteoid tissue formation means score values comparison among the four groups at eight weeks post – surgery.

Group	No.	Mean	±SD	Chi-Square	Sig.
Crab source	5	2.58	0.383		
shrimp source	5	2.72	0.383		
+ve control	5	2.66	0.477		

Table (27) Mann-Whitney test values of osteoid tissue formation mean score in surgical bone defects at eight weeks post – surgery interval.

Groups	Value	Sig.
-ve control vs. crab source	1.500	0.016
-ve control vs. shrimp source	1.000	0.013
-ve control vs. +ve control	3.000	0.037
Crab source vs. shrimp source	10.000	0.549
Crab source vs. +ve control	11.500	0.817
shrimp source vs. +ve control	11.500	0.811

DISCUSSION

Ideal bone substitutes should display osteogenic, osteoinductive, and osteoconductive properties. They should be degraded and gradually replaced by newly formed bone⁸. Polymers of natural origin are attractive options, mainly due to their similarities with the extracellular matrix (ECM) as well as chemical versatility and biological performance⁹. Chitosan has been reported as a potential natural polymer material for promoting bone regeneration because of its apparent osteoconductive and bio-degradable properties¹⁰. The availability of the raw material of chitin in Iraq in addition to biological properties gave us the impetus for chitosan preparation and using it as bone substitute material.

Clinical healing of all animals progressed uneventfully, no deaths occurred in all animals throughout all periods in this study and no change in the living habit or loss of appetite. This could be interpreted by the provision of comprehensive care, submission of extremely sterile surgical procedures, the daily cleaning and disinfection of animal house, good nourishment and the reasonable weather during postoperative care¹¹.

Radiographical Evaluation Using ImageJ Program

In this study, the conventional radiography was used to assess acceleration of bone healing. The advantage of conventional film-screen is the high resolution compared with computed radiography¹². Unfortunately, conventional radiography (which is considered the most widely used auxiliary examination in dentistry) presents some limitations due to low sensibility and high inter-examiner disagreement^{13,14}. For that reason, radiographs were converted into digital images and their gray scale values used to clarify and analyze healing of created bone defects. No adverse reactions or complications were found radiographically in bone defects during the postsurgical intervals.

ImageJ program is a public, domain, Java-based image processing program developed at the National Institutes of Health (NIH), which calculates area and pixel value statistics for user-defined selections¹⁵. This program was used in the present study for radiographic assessment since it fulfills most of routine image processing and analysis requirements. Meantime the large number of automated image segmentation algorithms will enable the operator to pick the most suitable one, which is considered a significant advantage^{16,15}. ImageJ calculates area as a number of pixels; also it measures density in pixels depending on the gray tone difference in pixel value statistics for user-defined selections¹⁷.

For mean gray values, it is known that the higher the gray value of a pixel, the higher the absorbance of X-rays for the given pixel is. As X-rays get absorbed more, the pixel has a higher gray scale value in the 0-255 scale (where 0 is for black while 255 for white) meaning increased radio-opacity due to bone formation or presence of bone like substances. Any surgical bone defects with no bone graft at the immediate post-surgical period will usually show complete radiolucency

which changes with time into opacity of different density as a result of healing and this is indicated by an increase in mean gray scale values¹⁸. By this way, bone healing process was evaluated and monitored in this present study.

For mean gray scale values, no significant difference was obvious between the four group defects at the two week post-surgical intervals with low mean gray scale values and no evident bone formation. Chitosan appeared homogenous and radiolucent in immediate postoperative radiography¹⁹. For visibility of bone changes, the bone mineralization should be at least 40 percent; otherwise, it is not visible in the radiograph²⁰.

At the fourth week post-surgical interval, a significant difference was evident in mean gray values between negative control defect group and crab source, shrimp source and positive groups with higher values in the latter three groups (137.35, 137.41, and 137.31 respectively) compared to negative control defects (115.51). The difference in mean gray scale values reflects the differences in the opacity recognized and thus different rates of bone formation of the bone defects were obtained. The difference in mean gray scale values may indicate that bone formation has already began in defects stimulated by chitosan biomaterial in faster rate than that in negative control surgical bone defects in which healing seemed to be also occurring, but in slower rate.

At the sixth and eighth week, mean gray scale values showed no significant difference between all four groups but the mean gray values were higher than the values recorded in the second and fourth postoperative intervals which reflect that the bone formation and bone density proceeded uneventfully and without any complications. In this study, there was a trend of greater radiopacity (represented by increase in mean gray scale) in all chitosan filled bone defects when comparing with negative control bone defects. This result can be explained by the characteristics of chitosan, which is an osteoinductive material that stimulates the release of growth factors, differentiation and cell aggregation in the wound, and thus promoting and accelerating the regeneration of bone tissue^{21,22}, proposed that chitosan can increase mineralization by upregulating the associated genes as a mechanism for the osteogenesis of this substance.

Histopathological evaluation

Histological evaluation of the tissue adjacent to implanted materials has been the most commonly used method of evaluating the biocompatibility and tissue responses to biomaterials²³.

At the end of the second week post-surgery, the crab source chitosan, shrimp source chitosan and positive control bone defects showed moderate to severe degree of inflammatory response with mean values were 2.26, 2.32 and 2.26 respectively. The negative control defect revealed mild to moderate inflammation with mean value = 1.74 with significant difference between the four groups. This mean chitosan induces an acute inflammatory response which characterized by migration of neutrophils to the implant site and this finding was similar with that reported by Hutmacher *et al.*, (1998) and Li *et al.*, (2009)^{24,25} but was different from other researchers who reported no inflammatory significant difference between chitosan and control groups²⁶. This difference in result with other researcher could be due to the variation in DDA of chitosan, and the form of chitosan used in our study which was unmodified chitosan powder whereas other studies used it as compounds with some other materials like hydroxyapatite and calcium sulfate. Chitosan with low DDA induced high degree of inflammatory response when compared with high DDA chitosan^{27,28}. This inflammatory response subsided in time and associated with early breakdown and erosion of chitosan particles and this could be due to lysosomal enzymes of these inflammatory cells and this chitosan particles degradation was also documented by other researchers^{27,29}.

Chitosan promotes the migration of inflammatory cells which are capable of production and secretion of a large group of pro-inflammatory products and growth factors at a very early phase of healing. Chitosan enhances the functions of inflammatory cells such as polymorph nuclear leukocytes (PMN) (phagocytosis, production of osteopontin and leukotriene B₄), macrophages (phagocytosis, production of interleukin (IL-1), transforming growth factor β 1 and platelet-derived growth factor). As a result, chitosan promotes granulation tissue formation and organization and in turn help in healing of large openwounds in animals^{30,31}. In this study, there was significant difference in granulation tissue formation between chitosan treated bone defects (freshwater crab derived chitosan, marine shrimp derived chitosan and imported chitosan filled defects) and negative control group (left filled with blood only) but no woven bone formation was seen in all groups at two weeks intervals post operatively. With time progressing, new bone formation started at a rapid rate in chitosan filled bone defects in comparing with blood filled bone defect (negative control group)

At four weeks period. Early signs of osteoid tissue formation were observed, with the high mean score in freshwater crab derived chitosan, marine shrimp derived chitosan and imported chitosan filled defects (0.76, 0.82, 0.76 respectively). Chitosan reported to promote the differentiation of mesenchymal stem cells into osteoblasts and facilitated the formation of bone in vitro³² and also had osteogenic activity on artificially made bone defects in animal models (in vivo)^{33,34}.

The more attractive and encouraging feature at the end of six weeks postoperative interval was the appearance of profuse quantity of osteoid tissue in all three chitosan filled bone defects (mean = 2.58, 2.52, 2.32) with a highly significant difference over negative control bone defect. This tendency of increased new bone formation with the increase time of chitosan implantation agreed with finding of Al-sarrag and Yassen, (2008)³⁵.

With the end of eight weeks interim, high significant difference was noticed in relation to osteoid tissue formation between the negative control bone defects (mean = 2.00) and chitosan filled bone defects (mean= 2.58, 2.72, 2.66) in which more organized mature lamellar bone was noticed . No remnants of chitosan particles were noticed owing to complete degradation of the material. These results suggest that this material acts simply as a biofunctional filler material and may play a more active role in osteogenesis^{33, 34,36,37,38}.

REFERENCES

- [1] Baumhauer J, Pinzur MS, Donahue R, Beasley W, Digiovanni C. (2014).Site selection and pain outcome after autologous bone graft harvest. *Foot Ankle Int.* 35(2):104–107.
- [2] Khor, E and Lim, LY. (2003).Implantable applications of chitin and chitosan. *Biomaterials*; 24: 2339-249.
- [3] Zhang, J., Xia, W., Liu, P., Cheng, Q., Tahirou, T., Gu, W., and Li, B.(2010). Chitosan Modification and Pharmaceutical/Biomedical Applications. *Marine Drugs*; 8 (7): 1962–87.
- [4] Riviere JE, Papich MG. (2013) *Veterinary Pharmacology and Therapeutics*. John Wiley and Sons. 9th Ed. USA; Chapter 3: Pp: 280-283.
- [5] Baggot D J. (2001).The physiological basis of veterinary clinical pharmacology.; 1st Ed; Blackwell science Ltd. p 238.
- [6] Altaher AY, Alkharfy KM, Al-Hadiya BM, Khan RMA. (2006). Pharmacokinetics of Diclofenac in sheep following intravenous and intramuscular administration. *Veterinary Anesthesia Analgesia*; 33(4), 241-245.
- [7] Bancroft, J. D., & Gamble, M. (2002). *Theory & practice of histological technique*. 5th Ed. N.Y: Churchill Livingstone; Pp: 25-26.
- [8] De la Riva, B., Sanchez, E., Hernandez, A., Reyes, R., Tamimi, F., Lopez-Cabarcos, E.,Delqado, A.,Evora C. (2010). Local controlled release of VEGF and PDGF from a combined brushite-chitosan system enhances bone regeneration. *J Control Release*, 143:45–52.
- [9] Sun, J and Tan, H.(2013). Alginate-Based Biomaterials for Regenerative Medicine Applications. *Materials*, 6: 1285-1309
- [10] Seol Y.J., Lee J.Y., Park Y.J., Lee, Y.M., Rhyu, I.C. Lee, S.J., Han, S.B. , Chung, C.P. (2004). Chitosan sponges as tissue engineering scaffolds for bone formation. *Biotechnol Lett*; 26:1037–1041.
- [11] Stubbs, D.; Deakin, M.; Chapman-Sheath, P.; Bruce, W.; Debes, J. ; Gillies, R.M.; and Walsh, W.R. (2004). In vivo evaluation of resorbable bone graft substitutes in a rabbit tibial defect model. *Biomaterials*; 25(2):5037–5044.
- [12] Ramli K, Abdullah BJ, Ng KH, Mahmud R, Hussain AF. (2005).Computed and conventional chest radiography: a comparison of image quality and radiation dose. *Australas Radiol.*; 49:460–466.
- [13] Pearce AI, Richards RG, Milz S, Schneider E, Pearce SG (2007). Animal models for implant biomaterial research in bone: a review. *Eur Cell Mater*, 13:1–10.
- [14] Goes, P.; Lima, A.P.; Melo, I.M.; Rêgo, R.O.; and Lima, V. (2010). Effect of Atorvastatin in radiographic density on alveolar bone loss in wistar rats. *Braz Dent J* 21: 193–198.
- [15] Schneider CA, Rasband WS, Eliceiri KW (2012). NIH Image to ImageJ: 25 years of image analysis. *Nat Methods*. 9 (7): 671–675.
- [16] Collins, T. (2007). ImageJ for microscopy. *Bio Techniques*, 43: 25–30.
- [17] Nowzari, H.; Chee, W.; Yi, K.; Pak, M.; Chung, W.H.; and Rich, S. (2006). Scalloped dental implants: a retrospective analysis of radiographic and clinical outcomes of 17 Nobel Perfect TM implants in 6 patients. *Clin Implant Dent Relat Res*; 8(1): 1–10.
- [18] Gunaseelan, R, Prabhu, V, Praveen, B, Chandraskaran, M., Islam, MN, Lau, SH. (2010). Evaluation of bone quality in dental socket with two different approaches for ridge preservation using grey scale imaging and Novel Micro CT. *Dental Asia*: 22-27.
- [19] Martins EAN, Baccarin RYA, Moraes APL Mantovani CF, and Machado TSL, Hagen SCF.(2015). Evaluation of Chitosan-Glycerol Phosphate in Experimental Osteochondral Joint Defects in Horses. *Journal of Molecular and Genetic Medicine*, S4-002.
- [20] Haghight A, Hekmatian E, Abdinian M, Sadeghkhan E. (2011). Radiographic evaluation of bone formation and density changes after mandibular third molar extraction: a 6 month follow up. *Dent Res J*; 8(1):1-5.
- [21] Park YJ, Lee YM, Park SM, Shenn SY, Chung CP, Lee SJ. (2000).Platelet derived growth factor releasing chitosan sponge for periodontal bone regeneration. *Biomaterials*; 21:153–159.
- [22] Mathews S, Gupta PK, Bhone R, Totey S. (2011).Chitosan enhances mineralization during osteoblast differentiation of human bone marrow-derived mesenchymal stem cells, by upregulating the associated genes. *Cell Prolif.*; 44:537–549.
- [23] Anderson, JM. (2001). Biological Responses to Materials. *Annual Review of Materials Research* 31 (1): 81–110.
- [24] Hutmacher, D.; Kirsch, A.; Ackermann, K.; Huerzeler, M. (1998). Matrix and carrier materials for bone growth factors: State of the art and future perspectives. In *Biological Matrices and Tissue Reconstruction*; Springer: Berlin, Germany; Heidelberg, Germany; pp: 197–206.
- [25] Li, Z., Yubao, L., Yi, Z., Lan, W. and Jansen, J. A. (2009). In vitro and in vivo evaluation on the bioactivity of ZnO containing nano-hydroxyapatite/chitosan cement. *J. Biomed. Mater. Res.*, 93A: 269–279.
- [26] Ezoddini-Ardakani, F., Navabazam A, Fatehi, F, Danesh-Ardekani, M., Khadem S., and Rouhi, G. (2012). Histologic Evaluation

- of Chitosan as an Accelerator of Bone Regeneration in Microdrilled Rat Tibias. *Dental Research Journal*, 9 (6): 694.
- [27] Hidaka, Y.; Ito, M.; Mori, K.; Yagasaki, H.; Kafrawy, A.H. (1999). Histopathological and immunohistochemical studied of membranes of deacetylated chitin derivatives implanted over rat calvaria. *J. Biomed. Mater. Res.*, 46, 418-423.
- [28] Freier, T.; Koh, H.S.; Kazazian, K.; Shoichet, M.S. (2005). Controlling cell adhesion and degradation of chitosan films by N-acetylation. *Biomaterials*, 26, 5872-5872.
- [29] Chevrier A, Hoemann CD, Sun J, Buschmann MD. (2007). Chitosan-glycerol phosphate/blood implants increase cell recruitment, transient vascularization and subchondral bone remodeling in drilled cartilage defects. *Osteoarthritis Cartilage*. 15:316-27.
- [30] Ueno, H.; Murakami, M.; Okumura, M.; Kadosawa, T.; Uede, T.; Fujinaga, T. (2001). Chitosan accelerates the production of osteopontin from polymorphonuclear leukocytes. *Biomaterials*, 22: 1667-1673.
- [31] Şenel, S. and McClure, S. J. (2004). Potential Applications of Chitosan in Veterinary Medicine. *Advanced Drug Delivery Reviews*, 56 (10): 1467-1480.
- [32] Klokkevold, P.R., Vandermark, L., Kenney, E.B., Bernard, G.W. (1996). Osteogenesis enhanced by chitosan (poly-N-acetyl glucosaminoglycan) in vitro. *J Periodontol*; 67:1170-1175.
- [33] Khanal, D.R., Choontanom, P., and Stevens, W.F. (1997). Clinical application of unmodified and modified chitosans in bone repair. 7th International Conference of Chitin and Chitosan (ICCC), At Lyon, France, Vol. II: 711-718.
- [34] Li H, Ge Y, Zhang P, Wu L, Chen S. (2012). The effect of layer-by-layer chitosan-hyaluronic acid coating on graft-to-bone healing of a poly (ethylene terephthalate) artificial ligament. *J Biomater Sci Polym Ed*; 23:425-38.
- [35] Al-Sarrag A.D, Yassen A.T. (2008). The effect of chitosan on osteogenesis, histopathological study in rabbits. *Bas J Surg.*, 14: 60-65.
- [36] Malette WG, Quigley HJ, Adickes ED (1986). Chitosan effect in vascular surgery, tissue culture and tissue regeneration. In: Muzzarelli R, Jeuniaux C, Gooday GW, editors. *Chitin in nature and technology*. New York: Plenum Press; p 435-442.
- [37] Borah G, Scott G, Wortham K, (1992). Bone induction by chitosan in endochondral bones of the extremities. In: Brine CJ, Sandford PA, Zikakis JP, editors. *Advances in chitin and chitosan*. New York: Elsevier Applied Science; p 47-53.
- [38] Muzzarelli, RAA. Biagini G, Bellardini M, Simonelli L, Castaldini C, and Fratto G (1993). Osteoconduction exerted by methylpyrrolidinone chitosan used in dental surgery. *Biomaterials*; 14, (1):39-43,